Immunohistochemical Analysis in Salivary Duct Carcinoma of the Upper Labial Mucosa: A Rare Case Report

JIGNA S SHAH¹, JAYA DUBEY², ALKA BULCHANDANI³

(CC) BY-NC-ND

ABSTRACT

Dentistry Section

Salivary Duct Carcinoma (SDC) is a rare typically high grade, aggressive malignancy arising from the ductal epithelium of salivary glands characterised by ductal formations and central necrosis having pathomorphological resemblance to ductal breast carcinoma. Parotid and submandibular salivary glands are the most commonly affected while very few cases involving the minor salivary glands of the palate, labial mucosa, floor of mouth have been reported. This high grade malignancy must be treated aggressively by complete local excision with radical neck dissection and postoperative radiation therapy seems to offer maximum benefit for the patients. This article highlights a case of a 80-year-old male patient having an intraoral ulcer over a swelling which was since five years on the left side of upper lip with left submandibular lymph nodes enlargement is reported. An immunohistochemical analysis of the biopsy specimen was carried out which concluded a SDC. The swelling was surgically excised followed by postoperative radiotherapy and adjuvant chemotherapy. The patient was on a regular follow-up for two and a half years without any local recurrence or distant metastasis.

CASE REPORT

A 80-year-old male patient was relatively asymptomatic before five years when he noticed a small pea sized swelling in the upper lip region which was gradually increasing in size but patient did not consult any doctor for the same. However, patient got concern when he noticed an ulceration over the same swelling since last 20 days. There was no pain or paraesthesia without any history of bleeding or pus discharge from the same. Then he consulted private hospital where Computed Tomography (CT) scan of head and neck region was done and patient was referred to a tertiary health care centre. Patient had no past medical history and family history. Patient was having a habit of bidi smoking 5-7 per day and Khaini (form of tobacco) placement in lower labial vestibule for 2-3 minutes for 8-10 times a day since 10 years.

On inspection a single ill-defined swelling of size approximately 2×2 cm was present extraorally over the left side of upper lip. Intra orally a single well defined ulcerative lesion having greyish white floor with well-defined white margins was present over the swelling of left labial mucosa [Table/Fig-1]. On palpation, swelling was well defined, smooth, lobular, and freely mobile with an overlying ulceration [Table/Fig-2]. Ulcer was having a nodular base, firm consistency, non tender without any fixity to the underlying structure or any bleeding/discharge. Left submandibular lymph nodes were palpable, enlarged, firm in consistency and mobile. In addition to this, patient had smoker's melanosis, nicotina stomatitis and homogenous leukoplakia. Clinically, there were diffuse melanin pigmentation in the oral cavity, blanching of the palate, inflamed minor salivary glands of palate and homogenous white patches in relation to bilateral buccal mucosa and alveolar ridges. Clinically, minor salivary gland neoplasm, squamous cell carcinoma and tuberculous ulcer were suspected.

Chest X-ray of the patient was normal. Contrast CT scan of the head and neck region revealed 29×25×19 mm sized heterogeneously enhancing solid nature lesion in upper lip on the left side with internal vessels [Table/Fig-3]. Also, few enlarged lymph nodes were noted in left submandibular region largest measuring 25×18 mm in size. After performing incisional biopsy the sample was send to Oral Pathology Department. Histopathological examination revealed a

Keywords: Adenocarcinoma, Comedonecrosis, Minor salivary gland

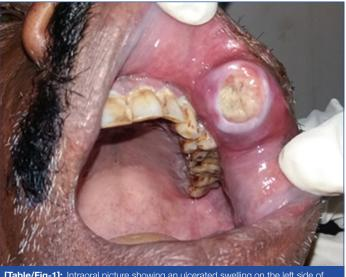

[Table/Fig-1]: Intraoral picture showing an ulcerated swelling on the left side of upper lip.

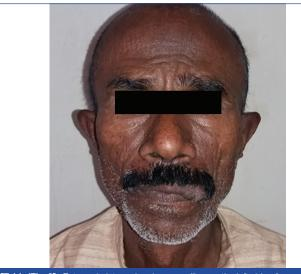

[Table/Fig-2]: Extraoral picture showing a swelling on the left side of upper lip.

poorly differentiated carcinoma favouring squamous cell carcinoma. Few areas of glandular structures and comedonecrosis were seen which was suggestive of adenocarcinoma [Table/Fig-4a,b]. Hence, Immunohistochemistry (IHC) was done which showed GCDFP-15, PR (focal weak positive 4-5%), Carcinoembryonic Antigen (CEA) and CK7 (creatine kinase) markers positive and P63 negative which concluded SDC.

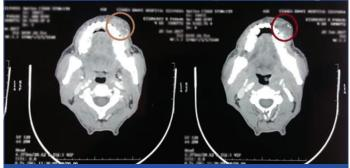

[Table/Fig-3]: Contrast CT scan shows heterogeneously enhancing solid lesion in labial mucosa.

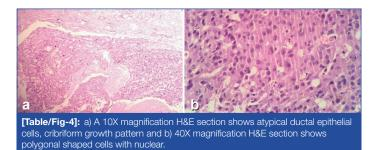

In present case of SDC of upper labial mucosa staging of lesion was done T2 N1 M0 i.e., stage 3 was reported. The lesion was surgically excised with radical neck dissection followed by postoperative radiotherapy with adjuvant chemotherapy. Radiotherapy was given for four weeks and carboplatin 100 mg/m² weekly. Patient was disease free and on regular follow-up since two and a half years [Table/Fig-5].

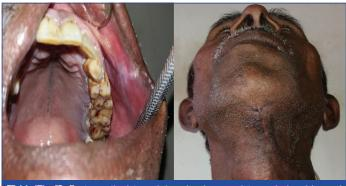

[Table/Fig-5]: Postoperative intraoral view showing complete surgical excision and extraoral view showing radical neck dissection of left side.

DISCUSSION

The SDC is a rare aggressive malignancy arising from the ductal epithelium of salivary glands characterised by ductal formations and central necrosis described by Kleinsasser O et al., in 1968 representing 1-3% of all malignant salivary gland tumour [1,2]. It was officially defined as a distinct clinicopathologic entity in the revised histologic classification of salivary gland neoplasms by the World Health Organisation (WHO) in 1990 [3,4]. It is also a type of rare adenocarcinoma showing cribriform pattern and comedonecrosis as seen in ductal carcinoma of breast [5].

Tumours of the minor oral salivary glands are generally stated to account for about 15% of all salivary gland neoplasms [6]. SDC predominantly affects male >50 years of age. Similarly the present case was of a 80-year-old male patient. Usually, patients notice

a slow growing painless mass initially and in advanced stages complain of pain, paraesthesia, pressure etc., due to facial nerve involvement in cases of parotid gland involvement. In the present case, patient had a complaint of a slow growing painless mass since 5 years. Also, there was an ulceration over the swelling located in the upper lip on the left side. There was no pain or paraesthesia without any history of bleeding or pus discharge from the same. The appearance of the ulcer was completely different from a usual squamous cell carcinomatous ulcer in which there are multiple red papillary projections, indurated base and borders with bleeding on slightest provocation and rapidly spreading in nature [5,7].

The asymptomatic slow growing swelling and the long duration (5 years) was most likely to be suggestive of a benign tumour. However, submandibular lymph node enlargement led us to the suspicion of conversion of a benign tumour into a malignancy [7]. Histologically, the poor differentiation of the lesion was suggestive of a poorly differentiated malignancy. Few areas of glandular structures and comedonecrosis led us for an immunohistochemical analysis [8].

The SDCs are immunoreactive for low and high molecular cytokeratin and markers such as CEA, LeuM1, and Epithelial Membraneantigen (EMA). Strong nuclear reactivity for Androgen Receptors (AR) is reported in all SDC. SDC cells are focally positive for apocrine marker GCDFP-15 and Mitochondrialantigen (MIA), and typically negative for S-100 protein, myoepithelial markers, and oestrogen and Progesterone Receptors (PR). P63 marker shows positivity for squamous cell carcinoma and is generally used in poorly differentiated carcinoma. PR was weakly positive which ruled out breast carcinoma. Gross Cystic Disease Fluid Protein 15 (GCDFP-15), Carcinoma embryonic antigen and CK7 were positive which confirmed SDC [9,10].

The differential diagnosis of SDC spans a range of low-grade and high-grade salivary gland malignant neoplasms, the most common ones of which include papillary cystadenocarcinoma, papillary cystic acinic cell carcinoma, high grade mucoepidermoid carcinoma and metastatic carcinoma of breast. Breast adenocarcinoma is among the most common adenocarcinomas to metastasise to the parotid gland. It has been suggested that negative oestrogen receptor together with diffuse intense staining for CEA favour a diagnosis of SDC over breast carcinoma. SDC should also be differentiated from high grade mucoepidermoid carcinoma. The presence of squamoid or intermediate basaloid cells and intracellular mucin characterises the latter [5,11].

It is more aggressive than the more common salivary malignancies with five year overall survival ranging from 42% (stage 1) to 23% (stage 4). The lesion was surgically excised with radical neck dissection followed by radiotherapy and carboplatin weekly due to the aggressive nature of the lesion. SDC in the present case might have arisen from a carcinoma expleomorphic adenoma taking into consideration the long duration and clinical appearance of the lesion [12,13].

CONCLUSION(S)

In the present case, according to TNM staging T2N1M0, it was a stage 3 cancer. A complete surgical excision of the swelling with radical neck dissection on the left side followed by postoperative radiotherapy with adjuvant chemotherapy gave us a disease free survival of two and a half years. Hence, although SDCs are aggressive in nature associated with metastasis and low survival rate, an early diagnosis and appropriate management improves the survival rates.

REFERENCES

 Kleinsasser O, Klein HJ, Hubner G. Salivary duct carcinoma. A group of salivary gland tumours analogous to mammary duct carcinoma. Arch Klin Exp Ohren Nasen Kehlkopfheilkd. 1968;192(1):100-05.

- [2] Kaur A, Boparai CD, Lakshman AR, Babu GS. Salivary duct carcinoma of minor salivary gland: A case report with review of literature. J Oral Res Rev. 2019:11(1):25-28.
- Seifert G, Brocheriou C, Cardesa A, Eveson JW. WHO International histological [3] classification of tumours tentative histological classification of salivary gland tumours. Pathol Res Pract. 1990;186(5):555-81.
- [4] Jalaly JB, Sanati S, Chernock RD, Dibe DG, El-Mofty SK. Salivary duct carcinoma and invasive ductal carcinoma of the breast: A comparative immunohistochemical study. Head and Neck Pathology. 2018;12(4):488-92.
- Rajini Kanth M, Ravi Prakash A, Sreenivas PR. Salivary duct carcinoma of the [5] minor salivary glands: A rare case report. J Clin Diagn Res. 2011;5(2):361-63.
- [6] Waldron CA, El-Mofty SK, Gnepp DR. Tumours of the intra oral minor salivary glands: A demographic and histologic study of 426 cases. Oral Surgery, Oral Medicine, Oral Pathology. 1988;66(3):323-33.
- Imaue S, Tomihara K, Hamashima T, Tomizawa G, Nomura K, Sasahara M, et al. Successful multimodal treatment of intra oral salivary duct carcinoma in a patient with multiple lymph node metastases: A case report. World J Surg Oncol. 2017;15(1):01-05.

- [8] Nakaguro M, Tada Y, Faquin WC, Sadow PM, Wirth LJ, Nagao T. Salivary duct carcinoma: Updates in histology, cytology, molecular biology, and treatment. Cancer Cytopathol. 2020;128(10):693-703.
- [9] Simpson RH. Salivary duct carcinoma: New developments-morphological variants including pure in situ high grade lesions; proposed molecular classification. Head Neck Pathol. 2013;7(1):48-58.
- [10] Mlika M, Kourda N, Zidi YS, Aloui R, Zneidi N, Rammeh S, et al. Salivary duct carcinoma of the parotid gland. Journal of Oral and Maxillofacial Pathology: JOMFP. 2012;16(1):134.
- Kuo YJ, Weinreb I, Perez-Ordonez B. Low-grade Salivary duct carcinoma or [11] low-grade intraductal carcinoma? Review of the literature. Head Neck Pathol. 2013;7(1):59-67.
- Tamaknand V, Nangarwal B, Choudhary D, Godara R, Garg P. Salivary duct [12] carcinoma: A case report. Journal of Evolution of Medical and Dental Sciences. 2016;5(50):3226-29.
- [13] Gilbert MR, Sharma A, Schmitt NC, Johnson JT, Ferris RL, Duvvuri U, et al. A 20-year review of 75 cases of salivary duct carcinoma. JAMA Otolaryngol Head Neck Surg. 2016;142(5):489-95.

PARTICULARS OF CONTRIBUTORS:

- Professor and Head, Department of Oral Medicine and Radiology, Government Dental College and Hospital, Ahmedabad, Gujarat, India.
- Postgraduate Student, Department of Oral Medicine and Radiology, Government Dental College and Hospital, Ahmedabad, Gujarat, India.
- Postgraduate Student, Department of Oral Medicine and Radiology, Government Dental College and Hospital, Ahmedabad, Gujarat, India.

NAME, ADDRESS, E-MAIL ID OF THE CORRESPONDING AUTHOR: Dr. Jaya Dubey,

Postgraduate Student, Department of Oral Medicine and Radiology, Government Dental College and Hospital, Ahmedabad, Gujarat, India. E-mail: jayadubey.dubey8.jd@gmail.com

AUTHOR DECLARATION:

- Financial or Other Competing Interests: None
- Was informed consent obtained from the subjects involved in the study? Yes
- For any images presented appropriate consent has been obtained from the subjects. Yes

PLAGIARISM CHECKING METHODS: [Jain H et al.] • Plagiarism X-checker: Sep 11, 2021

- Manual Googling: Dec 14, 2021
- iThenticate Software: Dec 30, 2021 (17%)

Date of Submission: Sep 09, 2021 Date of Peer Review: Nov 24, 2021 Date of Acceptance: Jan 03, 2022 Date of Publishing: Mar 01, 2022

ETYMOLOGY: Author Origin